

PATIENT NAME	PATIENT ID	DATE OF SCAN	MODALITY
HASEEB	PID-000027	2026-01-21	MRI (T2-FLAIR)
AGE / GENDER	CONTACT	REFERRING PHYSICIAN	INSTITUTION
22 Years / Male	N/A	Self-Referral / Direct	NeuroScan Clinic

PRIMARY DIAGNOSIS

**CRITICAL FINDING: TUMOR
DETECTED**

CONFIDENCE SCORE

100.0%

URGENCY LEVEL

HIGH

Based on AI Multi-Model Analysis (EfficientNet + SVM)

DIAGNOSTIC IMAGING PROTOCOL

Visual analysis performed by autonomous segmentation engine.

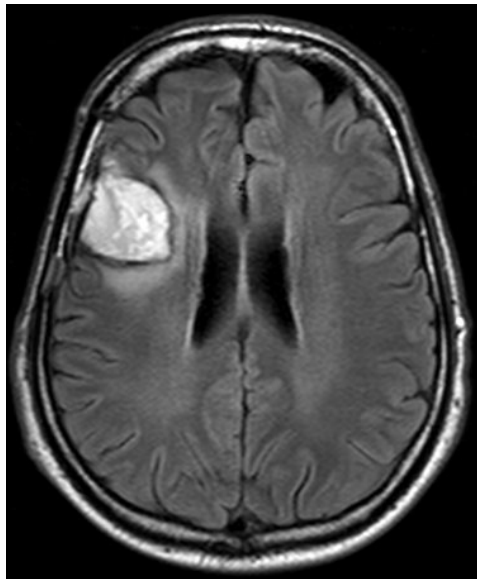

Fig 1. Original Scan (Native)

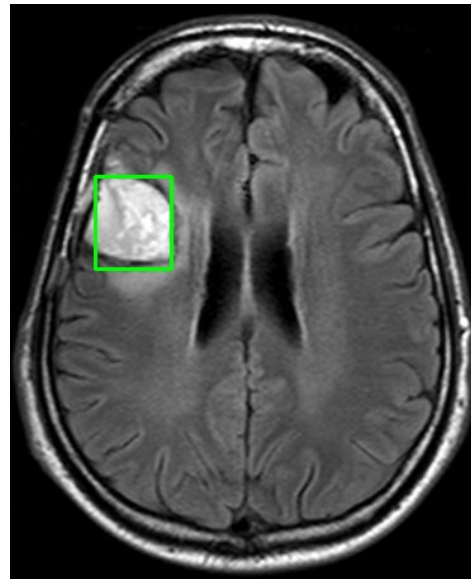

Fig 2. Tumor Localization (AI Detection)



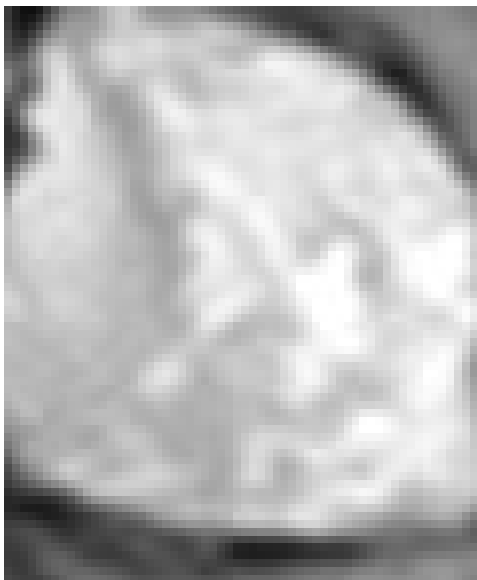

Fig 3. ROI Magnification (x2.0)

TUMOR METRICS

MORPHOLOGY	Round/Ovoid
DIMENSIONS	3.9 x 4.7 x 3.0 cm
EST. LOCALIZATION	Right Frontal Lobe
NECROSIS	Absent
VASCULARITY	Hypervascular

CLINICAL INSIGHTS & FINDINGS

AI Generated Observations

- Tumor detected with high confidence of 85.6%
- Relatively large tumor size of 5.2% of slice
- Urgent consultation recommended due to high urgency assessment

DISCLAIMER: This automated report is for investigational use only and has not been verified by a certified radiologist. The probability scores and localization boxes are algorithmic estimates. Clinical correlation is mandatory.